

350 cc MP saline
subglandular with mastopexy
(circumareolar)



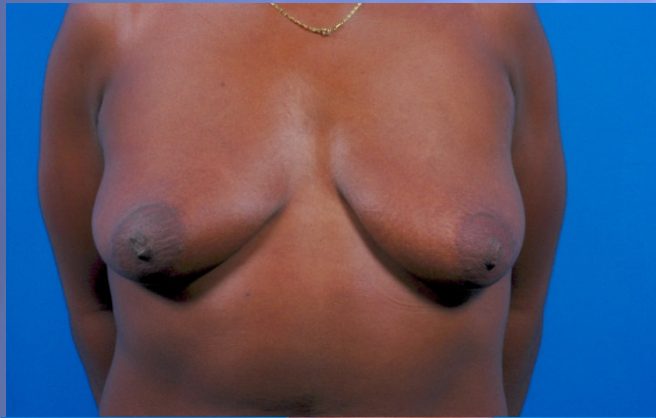

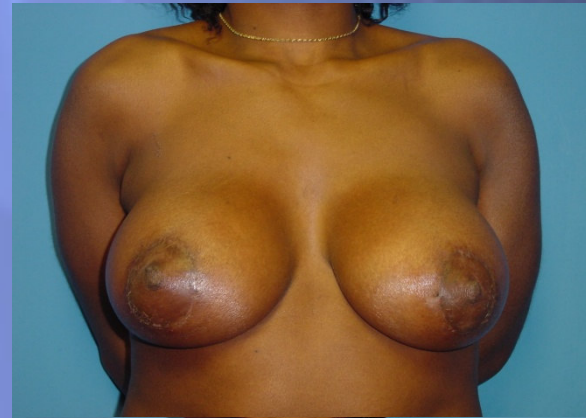

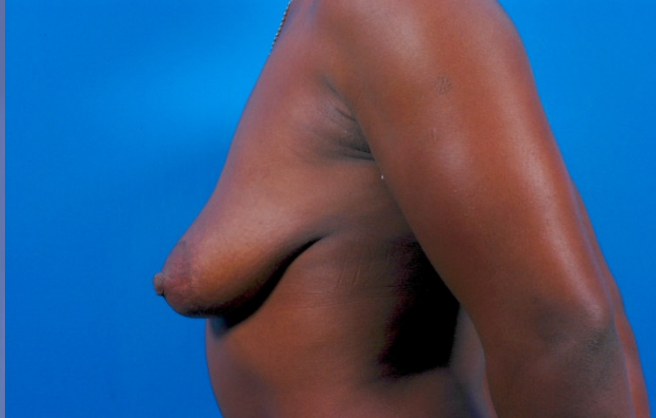

Case # 9



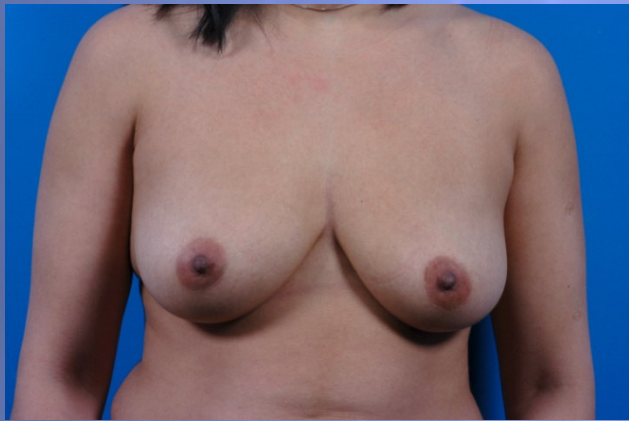

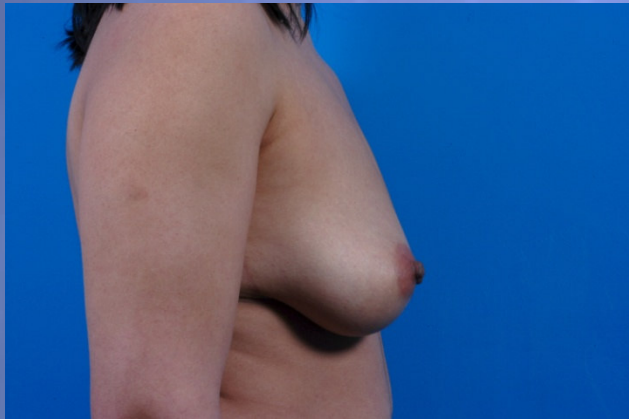

375 cc smooth round cohesive gel sub glandular



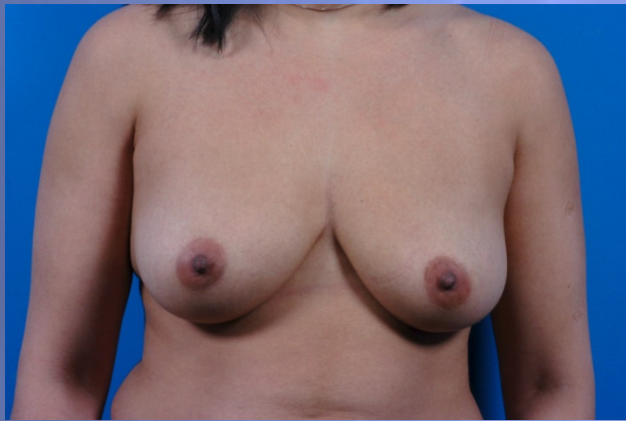

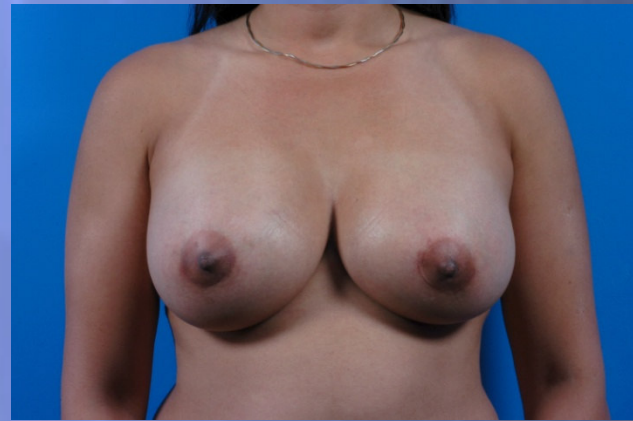

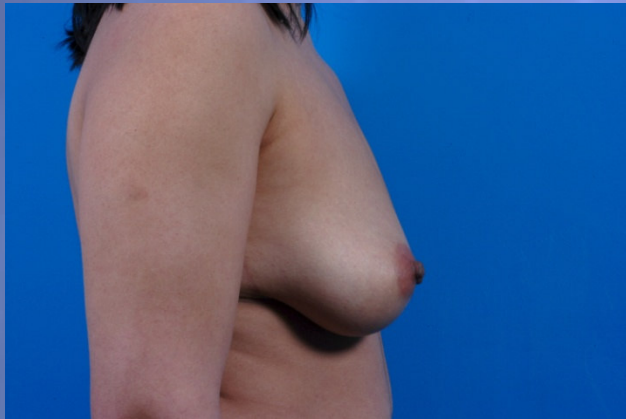

Patient Factors ?



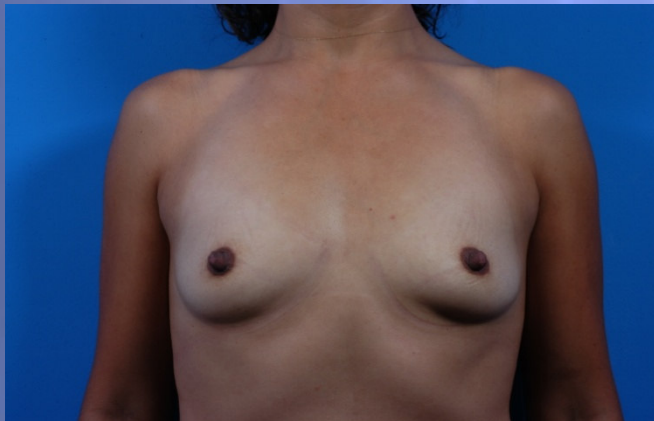

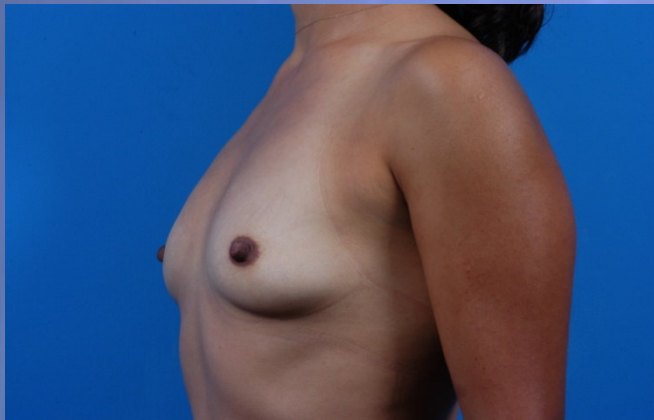

- ✦ Pre Op patient felt her breasts were asymmetric
- ✦ I did not
- ✦ Educated patient

300 cc CG HP Sub pectoral



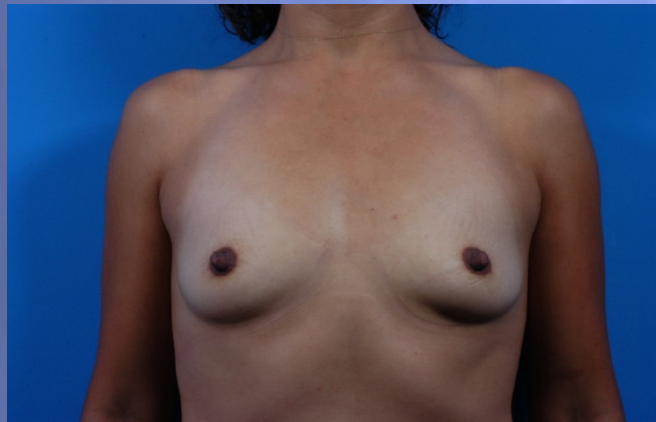

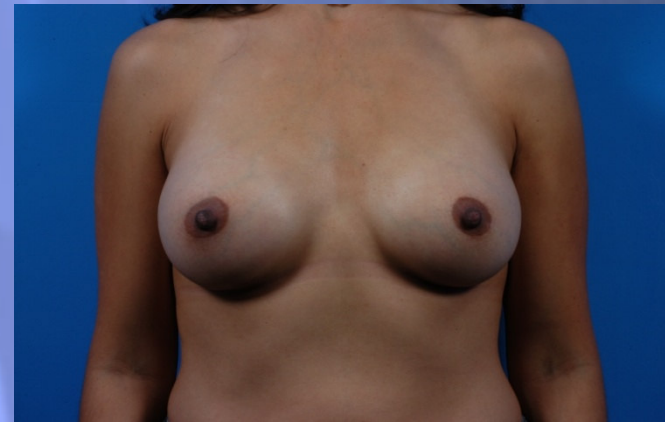

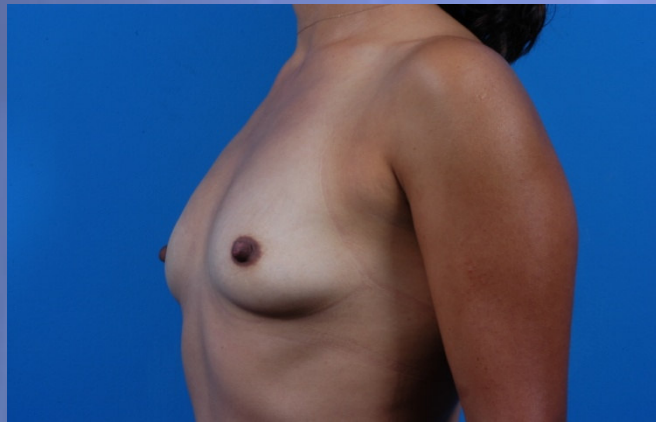

For Good Results

✦ Must Address

- ✦ Envelope

- ✦ Parachyma

- ✦ Implant Selection

- ✦ Patient Education- What is possible with the given anatomy

“Watch, learn, and do all you can here so you are prepared out there!”

Vasisht et al..